

# Morphology and biology of parasite responsible for scuticociliatosis of cultured olive flounder *Paralichthys olivaceus*

Bo-Young Jee\*, Yi-Cheung Kim, Mi Seon Park

Pathology Division, National Fisheries Research and Development Institute, 408-1, Kijang, Pusan 619-900, Korea

**ABSTRACT:** Based on the arrangement and shape of the buccal structure, scuticociliates isolated from cultured olive flounder *Paralichthys olivaceus* belonged to the family Uronematidae and showed many characteristics of *Uronema marinum*. There was variation in the morphometry of clinical isolates taken from different organs of infected flounder. However, the isolates did not show any significant difference in morphometry under cultured conditions. The ciliates were easily maintained in *in vitro* medium to which antibiotic agents had been added and which had been enriched with the raw brain tissue of a healthy olive flounder. The ciliates propagated in a wide range of both temperature (6 to 30°C) and salinity (10 to 35 ppt).

**KEY WORDS:** Olive flounder · *Paralichthys olivaceus* · Scuticociliatosis · *Uronema marinum*

Resale or republication not permitted without written consent of the publisher

## INTRODUCTION

Recently, scuticociliates have been recognized as being a serious pathogen in worldwide mariculture. Problems caused by these ciliates have been highlighted by reports of mass mortalities in both juvenile flounder *Paralichthys olivaceus* and turbot *Scophthalmus maximus*, adult sea bass *Dicentrarchus labrax*, and subadult southern bluefin tuna *Thunnus maccoyii* (Yoshinaga & Nakazoe 1993, Dykova & Figueras 1994, Dragesco et al. 1995, Munday et al. 1997). The farming of olive flounder *P. olivaceus*, which has become an important marine fish in land-based tank facilities, has been widespread in Korea. One problem associated with flounder farming in Korea is scuticociliatosis. Not only mass mortalities of fry but also high cumulative mortalities of juveniles caused by infection with ciliates have occurred frequently in many farms (B.-Y. Jee pers. comm.). Ototake & Matsusato (1986) recorded scuticociliatosis in cultured flounder for the first time. They suggested that the causative organism is a facultative parasite, opportunistically invading fish seriously stressed under unfavorable environments.

Although the culture characteristics of the ciliates, including optimal cultivation conditions, have been well established (Yoshinaga & Nakazoe 1993, 1997), little is known about the morphology or biology of the ciliate. In this paper we isolated the ciliate from infected flounder and described its morphological and biological characteristics to compare the present ciliates with other known scuticociliates.

## MATERIALS AND METHODS

**Fish.** Scuticociliate-infected fish (body length: 10 to 20 cm; n = 30) were obtained from a local land-based flounder farm, located in Kijang, Pusan, Korea, where the infection rate of scuticociliates was 100%, estimated by the presence of the ciliate in wet mounts ( $\times 100$ ). Tissue samples fixed in 10% neutral formalin were embedded routinely in paraffin, before sectioning at 5  $\mu$ m and staining with protein silver solution using the Bodian method.

**Morphology of ciliates.** Clinical isolates were prepared for wet mounts of both brain and skin tissues of infected fish using normal saline. Cultured ciliates were prepared as follows: The whole tissues of the

\*E-mail: protjee@nfrdi.re.kr

infected brain were put into 3 ml of normal saline in a tissue culture dish (35 × 10 mm, Corning) at room temperature. One ml of infected culture medium (with 10 ml of saline) was transferred into a 25 cm<sup>2</sup> tissue culture flask (Corning) at 17°C. The saline medium consisted of a 0.85% sterile physiological saline solution containing 0.1% antibiotic (penicillin-streptomycin, Sigma). The whole brain tissue of a healthy flounder (juvenile, avg 15 cm), in a raw state, was washed several times and added to the cultures, as food for ciliates. Ciliates were subpassaged (1 ml of infected culture medium was inoculated into 10 ml of fresh medium prepared as above), every 7 to 10 d. Cultures were maintained at 17 ± 1°C. Each clinical isolate was examined unstained to record vital characteristics. Cultured ciliates were fixed in formalin or Bouin's fluid, washed in distilled water and subsequently stained with Giemsa solution or by silver nitrate impregnation using standard techniques (Klein 1958, Foissner 1991). Stained or unstained ciliates were examined under a light microscope, and their sizes were measured using an ocular micrometer. For scanning electron microscopy, cultured ciliates were fixed in an equal volume of fixative (5% glutaraldehyde, 1 volume + 0.2 M sodium cacodylate, 1 volume) and washed with 0.2 M sodium cacodylate buffer, pH 7.4 at 4°C, followed by a post-fixative in 2% aqueous osmium tetroxide for 20 min. The specimens were placed on a fine mesh (10 µm) made of Nitex nylon netting, dehydrated in a graded ethanol series, critical-point-dried, and examined with a Jeol JSM-35 scanning electron microscope.

**Biology of ciliates.** The effects of temperature and salinity on viability and reproductive ability were investigated to estimate the biological characteristics of the ciliate. 0.1 ml of cultures (<10<sup>3</sup> cell ml<sup>-1</sup>) were inoculated into 10 ml of fresh medium in 25 cm<sup>2</sup> tissue culture plates containing juvenile flounder brain tissue as mentioned above, and then incubated at different temperatures (6 to 36°C) and salinities (5 to 50 ppt). To define whether temperature and salinity influence the ciliates, motility response was observed daily under a phase-contrast microscope, and growth response, estimated by the cell number, was checked at regular intervals during experimental periods.

## RESULTS

### Pathological and parasitological finding

Both the epidermal and dermal layers of the skin were severely narcotized, concomitant with the invasion of the ciliates. Many erythrocytes phagocytised by the ciliates were seen and a number of macrophages had accumulated. A number of ciliates were seen between dermis, causing extensive sloughing of the epidermis (Fig. 1a). In heavily infected fish, masses of ciliates were found to feed on host tissue within internal organs such as the muscles, gills, brain and kidney, causing dystrophic changes and necrosis. In some sections the ciliates were seen dividing (Fig. 1c).

The parasite removed from the infected fish was ovoid in shape and opaque, whereas the cultured ciliate was more slender and transparent. The ciliate was uniformly covered with short somatic cilia and possessed a prominent caudal cilium, which had a length approximately 2-fold that of the somatic cilia. The oral ciliation was inconspicuous in a live state and was located at the central part of the anterior ventral surface. The ciliate contained a single translucent contractile vacuole located near the posterior pole (Figs 1b & 2a).

### Silver impregnation and SEM observation

The morphometric characteristics of the specimens stained using silver impregnation are given in Table 1. The body was generally elongated with a rounded posterior and bluntly pointed anterior end. The ciliate was variable in size, ranging from 30 to 45 µm (n = 20) in length and from 10 to 20 µm (n = 20) in width. The ciliary meridians varied in number from 9 to 14 (n = 20). The bipolar kineties were more or less evenly spaced except in the first and last ones, which were located to the right and left of the buccal cavity (Fig. 2b). All kineties, except for kinety 11, which ended just in front of membranelle 1 (M1), joined the circular fibril, at the anterior end and posteriorly joined the posterior circular fibril, which opened between longitudinal kineties 1 and 10 (Fig. 2b). An inconspicuous scutica

Fig. 1. Scuticociliates infecting *Paralichthys olivaceus*. (a) Scuticociliates (arrows) massively invading the severely necrotized dermal layer. Silver impregnation, ×50. (b) Live ciliate showing caudal cilium (CC) and contractile vacuole (CV), ×400. (c) Silver-impregnated ciliate showing stomatogenetic stages representing scutico-filid (arrow), ×400. (d) Silver-impregnated ciliate showing the meridional arrangement of the ciliary row and cytoproct (arrow), ×400. (e) A Giemsa-stained ciliate showing macronucleus (MA) and micronucleus (MI), ×1000. (f,g) Photomicrograph of scanning electron microscopy of cultured ciliates. Scale bar = 2 µm. (f) Vento-posterior area detail. The contractile vacuole pore (CVP) is located between the kineties 1 and 2. CC: caudal cilium; SOC: somatic cilia. (g) Oral infraciliature detail. P: paroral membrane; M1: Membranella 1; M2: Membranella 2; M3: Membranella 3, CY: cytostome



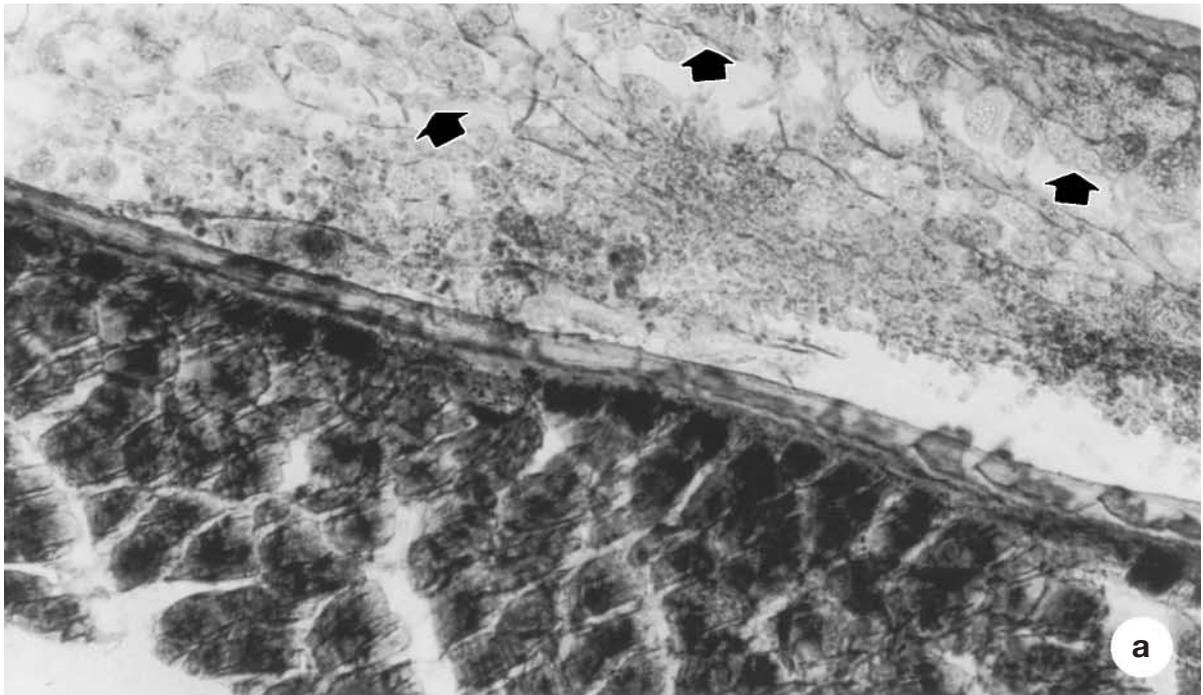

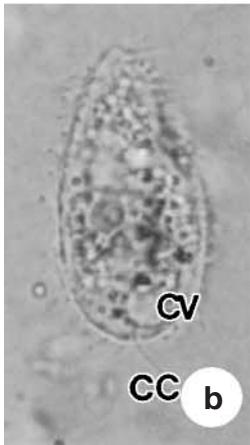

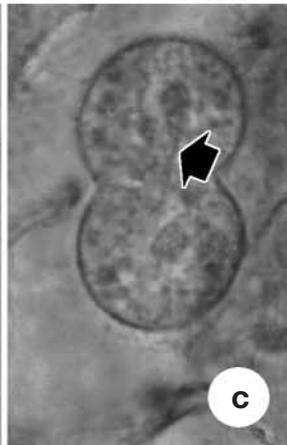

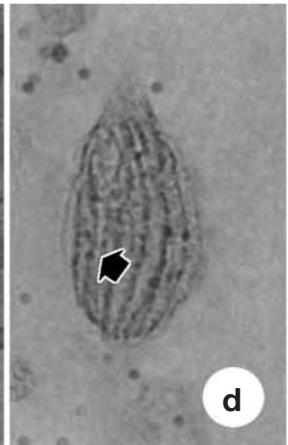

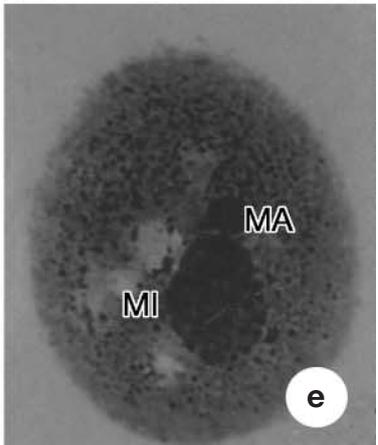

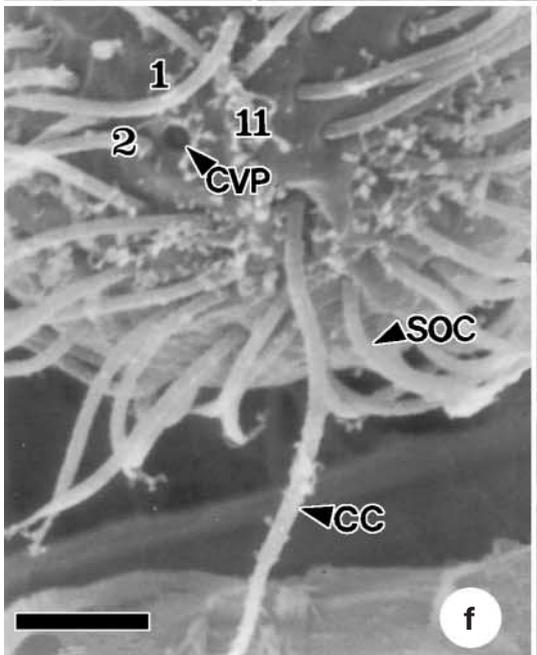

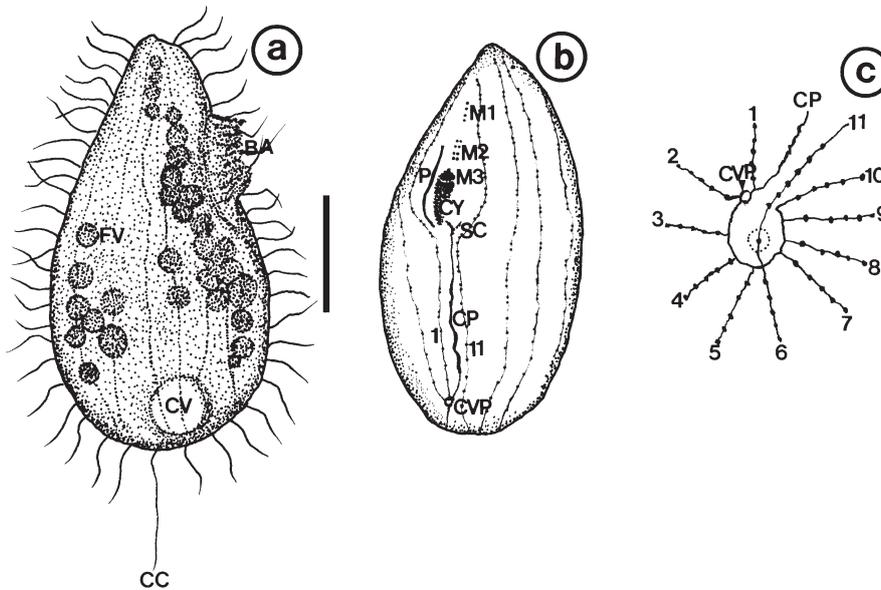

Fig. 2. Diagram of scuticolate belonging to the parasitic form *Uronema marinum* recovered from brain of cultured olive flounder *Paralichthys olivaceus*. Scale bar = 10  $\mu\text{m}$ . (a) Right lateral view of live specimen. (b) Ventral view of silver-impregnated specimen. (c) Posterior polar view of silver-impregnated specimen. BA: buccal apparatus; FV: food vacuole; CV: contractile vacuole; CC: caudal cilium. P: paroral membrane; M1: membranelle one; M2: membranelle 2; M3: membranelle 3; CY: cytostome; SC: scutica; CP: cytoproct; CVP: contractile vacuole pore. 1–11: bipolar kinetics

was located underneath the cytostomal area, usually with a V-shaped (hook-like) beginning (Fig. 2b). The elongate, shallow buccal cavity, possessed a tetrahymenal buccal apparatus and averaged 16.2  $\mu\text{m}$  (13 to 20  $\mu\text{m}$ ,  $n = 10$ ) in length (Fig. 2b). The paroral membrane (P) was found on the right side of the buccal cavity and averaged 7.4  $\mu\text{m}$  (7 to 8  $\mu\text{m}$ ,  $n = 10$ ) in length. It began near the posterior end of the buccal cavity and terminated at the middle membranelle 2 (M2). The anterior portion of the P was almost straight but the posterior portion was curved around the cytostomal area (Fig. 1g). The M1 was located in the anterior portion of the buccal cavity and averaged 2.5  $\mu\text{m}$

(2 to 3  $\mu\text{m}$ ,  $n = 10$ ) in length. The M2 averaged 2.4  $\mu\text{m}$  (2 to 2.5  $\mu\text{m}$ ,  $n = 10$ ) in length and appeared irregularly rectangular in shape. Membranelle 3 (M3) averaged 1.3  $\mu\text{m}$  (1 to 1.6  $\mu\text{m}$ ,  $n = 10$ ) in length and was located above the cytostomal area. The cytostome appeared to be irregular in shape, occupying a large portion of the cytostomal area. The cytoproct was located between the first and the last kineties in the posterior half of the cell and appeared as a long, irregular line (Figs 1d & 2b,c). Nuclei staining with May-Giemsa solutions revealed the presence of a large spherical macronucleus and a small micronucleus located above the anterior to middle portion of the cell (Fig. 1e).

Table 1. Morphometric characteristics of *Uronema marinum* from the present study and literature

Character	Thompson (1963)	Cheung et al. (1980)	Present study
Source or host	Salt water	Marine fish	Olive flounder
Body dimension ( $\mu\text{m}$ )			
Length	33.1	34.1 (32–38)	34.4 (30–45)
Width	17.4	15.8 (13–20)	16.4 (10–20)
Nuclei diameter ( $\mu\text{m}$ )			
Macronucleus	5	5	7.7 (5–11)
Somatic ciliature			
Number of kineties	15 (13–16)	10–13	11.4 (9–14)
Length of cilia ( $\mu\text{m}$ )	–	–	5.5 (4.5–7)
Length of caudal cilium ( $\mu\text{m}$ )	–	–	11 (9–14)
Oral ciliature ( $\mu\text{m}$ )			
Length of buccal cavity	16.3	18.9 $\pm$ 3	16.2 (13–20)
Length of undulating membrane	7.5	6.2 $\pm$ 1.8	7.4 (6.5–8)
Length of first membranelle	2.8	2.5 $\pm$ 0.5	2.5 (2–3)
Length of second membranelle	2.5	2	2.4 (2–2.5)
Length of third membranelle	1.3	1.2	1.3 (1–1.6)

**Morphometry of the ciliates**

The clinical isolates varied morphometrically with different affected parts of the host, while the cultured ciliates did not show variations in morphometry. The clinical isolates from the brain, which averaged  $43.3 \pm 4.28 \mu\text{m}$  (30 to 60  $\mu\text{m}$ , n = 20) in body length, were significantly larger ( $p < 0.05$ ) than those from the skin, which averaged  $34.9 \pm 2.36 \mu\text{m}$  (30 to 40  $\mu\text{m}$ , n = 20) in body length. However, these 2 ciliates did not show any significant difference in morphometry under cultured condition (Fig. 3).

**Effect of temperature on the ciliates**

No effects on propagation of the ciliate were observed at temperatures from 6 to 30°C (Table 2). At 36°C, cell division was not observed within 2 d, and thereafter the ciliate swelled and lysed (data not shown). At temperatures from 6 to 30°C, maximum ciliate densities were almost the same ( $2.2\text{--}2.5 \times 10^4 \text{ cell ml}^{-1}$ ) and achieved maximum densities proportional to the number of days of exposure.

**Effect of salinity on the ciliates**

No effects on the motility of the ciliates were observed at salinities from 25 to 35 ppt (Table 3). This result suggests that the optimum salinity for ciliates ranged from 25 to 35 ppt. At both at 5 and at 40 ppt, the ciliate stopped the ciliary beat within 6 h, then the shape of body became rounded and the cell was lysed.

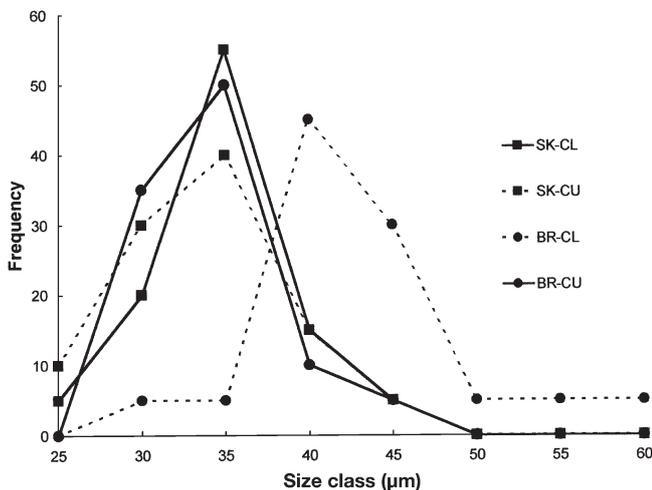

Fig. 3. Frequency distribution of body length of clinical (CL) and cultured (CU) scuticociliates from the skin (SK) and brain (BR) recovered from cultured olive flounder *Paralichthys olivaceus*. Each value is the mean (n = 20) of duplicated measurements

Table 2. Effects of temperature on propagation of scuticociliates recovered from cultured olive flounder *Paralichthys olivaceus*. Each value represents the mean of 3 replicate experiments. +: initial cell density ( $<10^2 \text{ cell ml}^{-1}$ ); ++: moderate cell density ( $10^2\text{--}10^4 \text{ cell ml}^{-1}$ ), +++: high cell density ( $>10^4 \text{ cell ml}^{-1}$ )

Temperature (°C)	Day								
	0	1	3	5	7	9	11	13	15
30	+	++	+++	+++	+++	++	++	++	++
24	+	++	+++	+++	+++	+++	+++	++	++
18	+	++	++	+++	+++	+++	++	++	++
16	+	+	++	++	+++	+++	+++	++	++
12	+	+	+	++	++	++	++	+++	++
6	+	+	+	+	+	++	++	++	+++

**DICUSSION**

Scuticociliates, previously regarded as exclusively free-living ciliates, have recently been recognized as a serious pathogen (Thompson 1963, Cheung et al. 1980, Bassleer 1983, Lom & Dykova 1992). Some species present in marine fish have been well studied (Cheung et al. 1980, Dragesco et al. 1995, Munday et al. 1997), while other ciliates associated with disease outbreaks have not yet been fully identified (Yoshinaga & Nakazoe 1993, Dykova & Figueras 1994). Dykova & Figueras (1994) have assigned tentatively the scuticociliates isolated from cultured turbot to either *Uronema marinum* or *Miamiensis avidus*. The present ciliate in olive flounder, readily identified as a scuticociliate by a distinctive scutica located below the oral ciliary field, belongs to the suborder Philasterina because its paroral membrane is shorter than the other oral structures (Corliss 1979). Of the 12 constituent families, its ciliate belongs to the family Uronematidae because its buccal apparatus consisted of an elongate shallow buccal cavity and paroral membrane and 3

Table 3. Effects of salinity on motility of scuticociliates recovered from olive flounder *Paralichthys olivaceus* at 18°C. Each value represents the mean of 3 replicate experiments. +++: no effect; ++: decreased motility; +: motility loss, -: cell lysis

Salinities (ppt)	Exposure time (h)							
	0	1	6	12	24	48	72	96
40	+++	+++	-	-	-	-	-	-
35	+++	+++	+++	+++	+++	+++	+++	+++
30	+++	+++	+++	+++	+++	+++	+++	+++
25	+++	+++	+++	+++	+++	+++	+++	+++
20	+++	++	++	+++	+++	+++	+++	+++
15	+++	+	++	++	+++	+++	+++	+++
10	+++	+	+	+	++	++	++	++
5	+++	+	-	-	-	-	-	-

membranelles were aligned with the long axis of the body (Thompson 1963). The ciliate is assigned to the genus *Uronema* on the basis of the shape of its buccal cavity, the fact that M1 consists of a single row of granules, and the location of the cytostome (Thompson 1963, Cheung et al. 1980, Small & Lynn 1985). There are only 2 other genera, *Philasterides* and *Miamiensis*, with a similar buccal apparatus. However, the buccal cavity of both *Philasterides* and *Miamiensis* is narrower or wider compared to that of *Uronema* (Mugard 1949, Thompson & Moewus 1964). The present ciliate had morphological characteristics, except for kinety number, very similar to those of the free-living marine form *U. marinum* Dujardin, which has been re-described by Thompson (1963). Cheung et al. (1980) have described a parasitic form of *U. marinum* which had the ability to invade fish and had a lower kinety number than that of *U. marinum*. Lom & Dykova (1992) considered *U. marinum*, which has 10 to 13 longitudinal kineties, to be facultative parasites of marine fish. The present ciliate is therefore identified as the parasitic phase of *U. marinum* on the basis of the following features: (1) a buccal structure identical to that of the free-living marine form of *U. marinum*, and (2) the ability to invade fish tissue.

The pathology of scuticociliate-infected flounder is very similar to that reported by Cheung et al. (1980) in marine fish infected *Uronema marinum* and that reported by Dykova & Figueras (1994) in turbot infected with a histophagous ciliate. The present ciliate is highly invasive and destructive to host tissue, ingesting host cells or tissue debris. It is noted that the present ciliate may be a histophagous species, acting on a serious pathogen in cultured flounder.

In the present study, a distinct morphometry of scuticociliates occurred in the clinical isolates examined. The body length of skin isolates was significantly smaller than that of brain isolates. However, the 2 groups showed a similar size under culture conditions. The data suggest that the food source affects the morphometry of the ciliate. This suggestion corresponds well with reports by Fenchel (1990), who demonstrated morphological changes attributed to starvation and refeeding in *Uronema marinum*.

It is noted that the present ciliate could propagate in a wide range of temperatures (6 to 30°C) and salinities (10 to 35 ppt). The biological characteristics of the present ciliate are very similar to those reported by some other authors (Hamilton & Preslan 1969, Parker 1976). They observed the same features in the *in vitro* growth response of *Uronema marinum*. It was noted that *in vitro* *U. nigricans* was marginal at temperatures of 10 to 25°C at salinities between 15 and 35 ppt (Crosbie & Munday 1999). Similarly, Cheung et al. (1980) noted occurrences of a wide fluctuation of both salinity

(21 to 31 ppt) and temperatures (8 to 28°C) during an epizootic caused by *U. marinum* at a marine fish aquarium.

In conclusion, the present study shows that the scuticociliate isolated from cultured olive flounder is a parasitic phase of *Uronema marinum*, a histophagous species, and that the food source affects the morphometry of the ciliates. The fact that the ciliate was found in a wide range of temperatures and salinities suggests that it may be difficult to control scuticociliatosis of cultured olive flounder by improving environmental factors such as temperatures or salinities.

#### LITERATURE CITED

- Bassleer G (1983) *Uronema marinum*, a new and common parasite on tropical saltwater fishes. *Freshw Mar Aquarium* 6:78–81
- Cheung PJ, Rigrelli RF, Ruggieri GD (1980) Studies on the morphology of *Uronema marinum* Dujardin (Ciliata: Uronematidae) with a description of the histopathology of the infection in marine fishes. *J Fish Dis* 3:295–303
- Corliss JO (1979) *The ciliated protozoa*. Pergamon Press, Oxford
- Crosbie PBB, Munday BL (1999) Environmental factors and chemical agents affecting the growth of the pathogenic marine ciliate *Uronema nigricans*. *Dis Aquat Org* 36: 213–219
- Dragesco A, Dragesco J, Coste F, Gasc C, Romestand B, Raymond JC, Bouxi G (1995) *Philasterides dicentrarchi* n. sp., (Ciliophora, Scuticociliatida), a histophagous opportunistic parasite of *Dicentrarchus labrax* (Linnaeus, 1758), a reared marine fish. *Eur J Protistol* 31:327–340
- Dykova I, Figueras A (1994) Histopathological changes in turbot *Scophthalmus maximus* due to a histophagous ciliate. *Dis Aquat Org* 18:5–9
- Fenchel T (1990) Adaptive significance of polymorphic life cycle in protozoa: responses to starvation and refeeding in two species of marine ciliates. *J Exp Mar Biol Ecol* 136: 159–177
- Foissner W (1991) Basic light and scanning electron microscopic methods for taxonomic studies of ciliated protozoa. *Eur J Protistol* 27:313–330
- Hamilton RD, Preslan JE (1969) Cultural characteristics of a pelagic marine hymenostome ciliate, *Uronema* sp. *J Exp Mar Biol Ecol* 4:90–99
- Klein BM (1958) The dry silver method and its proper use. *J Protistol* 5:99–103
- Lom J, Dykova I (1992) *Protozoan parasites of fishes*. Elsevier Science Publishers BV, Amsterdam
- Mugard H (1949) Contribution a l'etude des infusoires hymenostomes histiophages. *Ann Sci Natl Zool (Ser 11)* 10:171–268
- Munday BL, O'Donoghue PJ, Watts M, Rough K, Hawkesford K (1997) Fatal encephalitis due to the scuticociliate *Uronema nigricans* in sea-caged, southern bluefin tuna *Thunnus maccoyii*. *Dis Aquat Org* 30:17–25
- Otake M, Matsusato T (1986) Notes on scuticociliata infection of cultured juvenile flounder, *Paralichthys olivaceus*. *Bull Natl Res Inst Aquacult* 9:65–68 (in Japanese)
- Parker JG (1976) Cultural characteristics of the marine ciliated protozoan, *Uronema marinum* Dujardin. *J Exp Mar Biol Ecol* 24:213–226

- Small EB, Lynn DH (1985) Phylum Ciliophorea Doflein, 1901. In: Lee JJ, Hutner SH, Bovee EC (eds) An illustrated guide to the protozoa. Society of Protozoologists, Lawrence, Kansas, p 393–575
- Thompson JC (1963) A redescription of *Uronema marinum*, and a proposed new family Uronematidae. VA J Sci 15: 80–87
- Thompson JC, Moewus L (1964) *Miamiensis avidus* n.g., n. sp., a marine facultative parasite in the ciliate order Hymenostomatida. J Protozool 11:378–381
- Yoshinaga T, Nakazoe J (1993) Isolation and *in vitro* cultivation of an unidentified ciliate causing scuticociliatosis in Japanese flounder (*Paralichthys olivaceus*). Fish Pathol 28: 131–134
- Yoshinaga T, Nakazoe J (1997) Effects of light and rotation culture on the *in vitro* growth of ciliate causing the scuticociliatosis of Japanese flounder. Fish Pathol 32: 227–228

*Editorial responsibility: Wolfgang Körting,  
Hannover, Germany*

*Submitted: October 4, 2000; Accepted: April 4, 2001  
Proofs received from author(s): October 12, 2001*